

US EPA ARCHIVE DOCUMENT

2004 EPA STAR Graduate Fellowship Conference

Next Generation Scientists—Next Opportunities



Using Magnetic Resonance Imaging (MRI) to Obtain Shapes and Sizes of Pinniped and Cetacean Brain Regions that Depend on Thyroid Hormones for Maturation

^{1,2}Eric Montie, ¹Michael Moore, ¹Darlene Ketten, ¹Julie Arruda, ³Andrea Bogomolni, and ¹Mark Hahn

¹Woods Hole Oceanographic Institution (WHOI), Woods Hole, MA; ²Massachusetts Institute of Technology (MIT), Cambridge, MA; ³Cape Cod Stranding Network, Buzzards Bay, MA



Overview

Thyroid hormones (TH) play an integral role in neuro-development, particularly in the maturation of the corpus callosum, cerebellum, hippocampus, and inner ear (1). In rodents, persistent organic pollutants (POPs), particularly polychlorinated biphenyls (PCBs), interfere with TH signaling (2). These pollutants are widespread in the marine environment and magnify in marine mammals to very high levels (3). Brominated flame-retardants (BFRs) have also recently been shown to interfere with the TH term in experimental animals (4). Although at the present time BFR levels are much lower than PCBs, BFRs have been shown to biomagnify in marine mammals (5). Hence, there is concern that PCBs and BFRs with similar mechanisms of toxicity may affect neuro-development of marine mammals.

It is known about the variability of absolute and regional brain shape and size within a population of marine mammals and among species. Magnetic resonance (MR) imaging has recently been used by other researchers to study the neuroanatomy of the fetal common dolphin, the bottlenose dolphin, harbor porpoise, and the beluga whale (6-9). The benefit of this technique is non-destructive and non-invasive acquisition of external and internal in structure data, which minimizes dissection artifacts and allows more accurate determination of regional brain shapes and sizes. We are using x-computed tomography (CT) and MR imaging to better understand brain shape and size variability in both pinnipeds and cetaceans. Our research is to obtain total brain, hippocampus, cerebellum, and corpus callosum shapes and sizes (i.e. volume or area), as well as brain concentrations of BAs and BFRs, in order to test the hypothesis that neuroanatomical ratios are seen in animals with high levels of thyroid hormone disrupting chemicals. We have devised a detailed imaging and necropsy procedure to assess the neurodevelopmental health effects of thyroid hormone disrupting chemicals in marine mammals. To date, this procedure has been applied on one harbor seal (*Phoca vitulina*), two common dolphins (*Delphinus delphis*), one grey seal (*Halichoerus grypus*), and one Atlantic fe-sided dolphin (*Lagenorhynchus acutus*). In this presentation, we report results of CT / MR imaging and necropsy of a common dolphin.

Approach

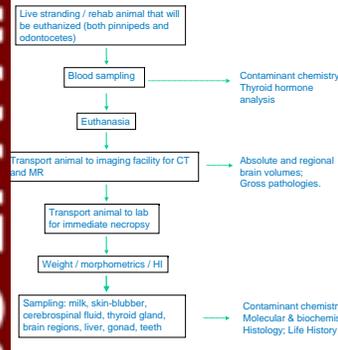

Figure 1. Imaging and necropsy procedure.

Methods

Specimen



Figure 2. Specimen CCSN04-191-D0. The specimen was an adult female common dolphin (CCSN04-191-D0) that stranded alive at Squaw Island, Hyannisport, MA on September 6, 2004. The animal was moving in small circles, rolling, and lying to the right side. Because of poor health, the animal was euthanized at 12:25 by members of the Cape Cod Stranding Network, Buzzards Bay, MA. Total length and weight was 207 cm and 80 kg. At 15:00, the animal was transported to the WHOI and stored at 40°F with ice surrounding the head. A letter of authorization from the National Marine Fisheries Service (NMFS) Northeast Region allowed the possession of marine mammal carcasses and parts.

CT Imaging

On 09/07/04 at 13:00 (approximately 24 hrs post-mortem), the specimen was transported to the CT facility at WHOI. Four separate scans were completed and focused on the head, whole body, lungs, and ears.

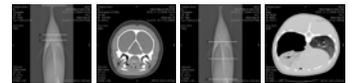

Figure 3. CT imaging of head and whole body with focus on lungs.

MR Imaging



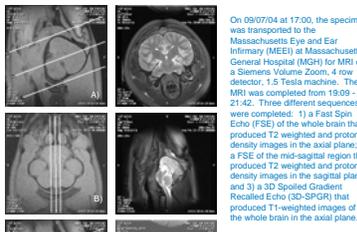

Figure 4. MR imaging of head. A) FSE whole brain; B) FSE mid-sagittal region; C) 3D-SPGR.

Image Analysis

Computer-generated 3D models and volume estimates were completed using Amira 3.1 software (TGS Template Graphics Software, Inc.).

Whole brain. A frontal series of 64, T2-weighted images acquired during the FSE sequence was used to segment the whole brain into gray matter (GM), white matter (WM), and cerebrospinal fluid (CSF). Automatic thresholding was performed to select the voxel intensity values that characterized GM, WM, and CSF. From these label fields, 3D models and volume estimates were completed. GM, WM, and CSF of the whole brain were added for a brain volume estimate. This volume estimate was converted to an estimated weight by multiplying the total brain volume by the specific gravity of brain tissue (1.036 g/cm³).

Cerebellum. The hemispheres, mesencephalon, and the brainstem were removed from the whole brain label field. 3D models and volume estimates were completed for GM, WM, and CSF.

Corpus Callosum and Fornix. A mid-sagittal slice of a T2-weighted image acquired during the FSE sequence of mid-sagittal region was used to manually trace the corpus callosum and fornix. From this label field, the area was calculated.

Hippocampus. From the T2-weighted images acquired during the FSE sequence of the whole brain, the left and right hippocampus were manually traced. 3D models were created and volume estimates were calculated from the label field.

Necropsy and Brain Dissection

After MR imaging, the animal was transported to WHOI and stored at 40°F with ice surrounding head. Necropsy commenced on 09/09/04 at 07:55. Samples were collected for histopathology. Blubber, cerebrospinal fluid, thyroid, liver, and brain regions (pulmonary gland, frontal cortex, corpus callosum and chondroid pleura, hypothalamus, hippocampus, and cerebellum WM and GM) were collected for PCB, BFR, and halogenated phenolic analyses.

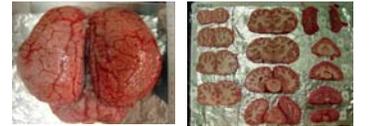

Figure 5. Total brain weight was 936.0 g. The brain was sectioned in the coronal plane 1-2 cm in thickness. Brain regions were collected using ultra-clean procedures to minimize chemical contamination.

Results and Discussion

Brain 3D Reconstructions and Size Estimates

Whole brain
The brain volume estimates were: GM = 370.94 cm³; WM = 353.60 cm³; CSF = 207.52 cm³; and total brain = 932.06 cm³. The estimated brain weight was 965.61 g, while the actual brain weight was 936.00 g. The overestimation may be explained by CSF fluid loss when weighing the brain. Common dolphins ranging from 55 kg to 86 kg had brain volumes from 664cm³ to 990 cm³ (10).

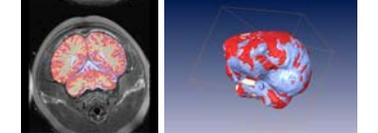

Figure 6. Label map and 3D reconstruction of brain. Red = GM; tan = WM; blue = CSF.

Cerebellum

The cerebellum volume estimates were: GM = 69.52 cm³; WM = 37.51 cm³; CSF = 57.72 cm³; and total cerebellum = 164.75 cm³. Common dolphins ranging from 55 kg to 86 kg had cerebellum volumes from 92.66 cm³ to 136.10 cm³ (10).

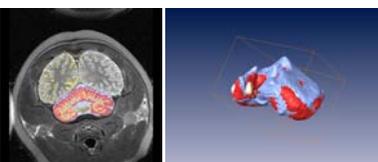

Figure 7. Label map and 3D reconstruction of cerebellum. Red = GM; tan = WM; blue = CSF.

Corpus Callosum and Fornix

The corpus callosum and fornix midsagittal area was 1.90 cm². The average midsagittal corpus callosum in humans is 6.24 cm² (11). The small corpus callosum in odontocetes is consistent with the behavioral and electrophysiological evidence for a high degree of hemispheric independence (as cited in 8).



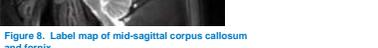

Figure 8. Label map of mid-sagittal corpus callosum and fornix.

Hippocampus

The hippocampus volumes were: left = 0.68 cm³; right = 0.71 cm³. The average hippocampus volume in humans is 1.90 cm³ (12). These findings are consistent with earlier neuroanatomical studies in odontocetes, which found the hippocampus to be drastically decreased dorsally but well developed ventrally (13).

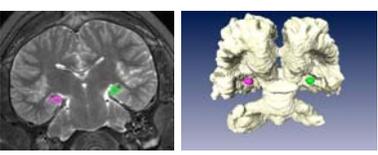

Figure 9. Label map and 3D reconstruction of the left and right hippocampus with surrounding white matter. Left = green; right = magenta.

Gross Pathology

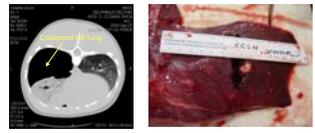

Figure 10. Collapsed left lung revealed by CT and necropsy. Cyst-like capsules present in left and right lungs.

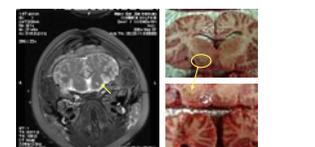

Figure 11. T2-weighted MR images suggested a necrotic region with dimensions 0.7cm x 0.4 cm located in the ventral region of the left thalamus. Internal exam revealed a yellow, necrotic region in the ventral part of the left thalamus in section #6.

Future Work

- 1. Increase sample size and determine the variability of absolute and regional brain shape and size within a population of marine mammals and among species.
2. Perform chemical analysis of plasma, CSF, blubber, liver, and brain regions.
3. Test the hypothesis that shape and size alterations are seen in animals with high levels of thyroid hormone disrupting chemicals.

References

1. Anderson, G., Thyroid hormone and the brain. Frontiers in Neuroendocrinology. 2001; 22: p. 1-17.
2. ... (omitting repetitive text) ...

Acknowledgements

I would like to thank the following for assistance: Cape Cod Stranding Network staff (Katie Touhey, Kristen Pachett, Betty Lambert, Brian Sharp, Katie Swails, Sarah Harvey, Trish O'Callaghan), Darlene Ketten's Lab (Scott Cramer, Iris Fischer), National Marine Fisheries staff (Brendan Hurley, Misty Nelson, Brenda Rowe), Scott Garvin, Greg Early, and Gerry Schneider. I would also like to acknowledge Dana Hartley and NMFS Northeast Region for the authorization letter allowing the possession of marine mammal parts. Funding provided by EPA STAR program, Office of Naval Research, the National Woman's Farm and Garden Association/Warren Sanders McNaughton Scholarship, Quebec Labrador Fund/Atlantic Center for the Environment/Sounds Conservancy Grants Program, WHOI Biology Education and Academic Programs Office.

